Uterine Lipoleiomyoma

Gargade Chitrawati B¹, Deshpande Rangrao H²

¹Dr. Gargade Chitrawati B, Associate Professor, Department of Pathology, BKL Walawalkar Rural Medical College, Derwan, India, ²Dr. Deshpande Rangrao H, Professor & Head of Department, Department of Pathology, BKL Walawalkar Rural Medical College, Derwan, India.

Address for Correspondence: Dr Gargade Chitrawati B, E-mail: chitragargade@yahoo.com

Abstract

Uterine fibroids or leiomyomas are benign tumors of the uterine smooth muscle. A rare form of these tumors is uterine lipoleiomyoma - benign tumor consisting of a mixture of adipocytes and smooth muscle cells. Lipoleiomyomas of the uterus are typically found in peri and postmenopausal women. Here, we report a case of lipoleiomyoma in a 36 year old woman. We report this case of uterine lipoleiomyoma because of its rarity.

Keywords: Lipoleiomyoma, Uterus, Postmenopausal, Adipose Tissue, Smooth Muscles.

.....

Introduction

Lipoleiomyoma is one of the rarest benign neoplasms of uterus; reported incidence varies from 0.03% to 0.2% [1]. Lipoleiomyomas of the uterus are typically found in postmenopausal women. Many of these patients are asymptomatic, but in some patients symptoms are similar to those of uterine leiomyomas, such as pelvic discomfort, heaviness and pressure or vaginal bleeding. The tumor consists of long intersecting bundles of bland, smooth muscle cells admixed with nests of mature fat cells and fibrous tissue [2, 3]. Pre-operatory diagnosis is possible using radiological imaging studies, such as ultrasound or computed tomography scanning of pelvis, but the condition may be mis-diagnosed as an ovarian teratoma or even another uterine neoplasm [4].

Case Report

A 36 year old woman attended the Gynecology department for menorrhagia and abdominal pain. Hysterectomy was done. On gross examination seen already cut opened specimen of uterus with a large fibroid measuring 13x10x6 cm. Fibroid on cut section showed whorled appearance. Histopathological examination revealed the tumor as lipoleiomyoma,

Manuscript received: 14th Dec 2015 Reviewed: 25th Dec 2015 Author Corrected: 04th Jan 2016 Accepted for Publication: 15th Jan 2016 consisting of smooth muscle cells and matures adipose tissue (Figure 1).

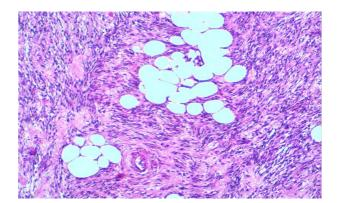

Figure 1: Lipoleiomyoma showing mixture of adipose tissue and smooth muscle

Discussions

Most leiomyomas predominantly occur in women of reproductive age and regress after the menopause, lipoleiomyomas usually occur in obese perimenopausal and post-menopausal women between 50 and 75 years of age. It is extremely uncommon under 40 Years [5]. Shanti Sri A reported a case of lipoleiomyoma in 26 years old lady [6] while uterine lipoleiomyoma was also seen in few patients older than 80 years of age [7]. In

Case Report

our case patient is 36 years old. Zaibun Nisa et al. also reported a case of lipoleiomyoma in 37 years old lady [8].

Clinically it is indistinguishable from other benign uterine neoplasms and may be asymptomatic or can present as pelvic mass with or without pain and menorrhagia [7].

Most of uterine lipoleiomyoma are diagnosed only after surgery or autopsy. However, newer imaging techniques are helpful in their preoperative diagnosis. Identification of fat within a uterine mass is a key to the diagnosis. USG, CT and MRI are the essential methods of diagnosing uterine lipomatous tumor. The first preoperative study on a case of uterine "fatty" tumour has been described by Jacobs and Markowitz in 1988 [9]. The characteristic sonological appearance of lipoleiomyoma is the presence of hyperechoic mass encased by hypoechoic rind [10].

Though imaging plays an important role in preoperative diagnosis and localization of the lipoleiomyoma, it is the final histopathological examination that confirms the diagnosis. Finding an admixture of mature adipocytes and smooth muscle cells on microscopy is required to designate a neoplasm as lipoleiomyoma.

Uterine lipoleiomyomas are most frequently found in the uterine corpus and are unusually intramural but can found anywhere in the uterus or cervix and can also be subserosal in location [11]. Few of these tumors are seen arising in cervix [12] and from parametrium in broad ligament [13]. These may be single or multiple, usually measuring 5-10 cm but can range from few mm to 32 cm in size [14]. A giant lipoleiomyoma is reported by Akanksha Jain [15]. In our case it was a single intrauterine mass measuring 13x10x6 cm and was present in corpus of uterus.

These tumors may contain microscopic foci of adipocytes resembling regular leiomyomas in gross appearance, or may have high amounts of adipocytes resulting in yellow and lobulated cut surface [16]. The tumor in our case was not looking yellow on gross examination but showed reasonable amounts of adipocytes on microscopy to designate it as lipoleiomyoma.

Lipoleiomyoma is an unusual fatty tumour of uterus. Uterine fatty tumours (UFT) or lipoleiomyomas (LLM) are a kind of leiomyomas composed of both fatty component and smooth muscles. Since first description by Lobstein in 1816 until 1966 only 131 cases of lipomatous uterine tumours (UFT) were initially reported. From the 70's up to date this number has been progressively growing to at least 357 cases around the world [17].

Lipoleiomyomas are composed histologically of variable amounts of smooth muscle, fat cells, and fibrous tissue.

Pathologically, lipomatous tumours of uterus are categorized into three groups,

1. Pure lipoma composed only of mature fat cells and is encapsulated.

2. Mixed type - Lipoleiomyoma, angiomyolipoma, fibromyolipoma etc along with various mesodermal tissue components adipose tissue, smooth muscles, fibrous component and connective tissue.

3. Malignant neoplasm like liposarcoma consisting of less differentiated fat cells that have undergone sarcomatous change.

Pure lipomas and liposarcoma of uterus are very rare and most of the reported cases are mixed type and lipoleiomyoma is the most common [18].

The histogenesis of lipoleiomyomas is still controversial and many theories are proposed [19]:

(1) Adipose metaplasia of smooth muscle or connective tissue into fat cells.

(2) Lipoclastic differentiation from misplaced embryonic fat cells.

(3) A tumour arising from misplaced embryonic remains of lipoblasts.

(4) Proliferation of perivascular fat cells accompanying the blood vessels into the uterus.

It is suggested that a number of various lipid metabolic disorders or other associated conditions, which are associated with estrogen deficiency as occurs in peri or post-menopausal period, possibly promote abnormal intracellular storage of lipids may be the reason for lipoleiomyomas in postmenopausal female[20].

Conclusion

Lipoleiomyoma is a rare benign tumor of the uterus and difficult to clinically distinguish it from a leiomyoma. A pre-operative diagnosis of lipoleiomyoma can be suspected in a postmenopausal woman with hyperechoic uterine lesion with a hypoechoic rim. The diagnosis is confirmed only by tissue diagnosis. We present this case for rarity and presentation at early age.

Funding: Nil, **Conflict of interest:** None. **Permission of IRB:** Yes

References

1. Prieto A, Crespo C, Pardo A, Docal I, Calzada J, Alonso P. Uterine lipoleiomyomas: US and CT findings. Abdom Imaging. 2000 Nov-Dec; 25(6):655-7.

2. Rollasson TP, Wilkinson N. Non neoplastic conditions of myometrium and pure mesenchymal tumours of the uterus. In: Fox H, Wells M, editors. Haines and Taylor Obstetrical and gynaecological pathology.5th ed. Edinburgh: Churchill Livingstone; 2003. p. 531.

3. Gentile R, Zarri M, De Lucchi F, Bellone F, Lapertosa G. Lipoleiomyoma of the uterus. Pathologica. 1996 Apr; 88(2):132-4.

4. Mylona S, Giannoulakos N, Roppa-Lepida N, Koutsodimitropoulou A, Batakis N. Uterine lipoleiomyoma: transvaginal ultrasound and computed tomography findings of an unusual entity. European Clinics in Obstetrics and Gynaecology. 2008 Oct 1; 3(3-4):135-7.

5. Maebayashi T, Imai K, Takekawa Y, Sasaki J, Otsuka H, Katsura Y, Mochizuki T. Radiologic features of uterine lipoleiomyoma. J Comput Assist Tomogr. 2003 Mar-Apr; 27(2):162-5.

6. Shanti Sri A and Padmaja P. International Journal of Advances In Case Reports, 2015; 2(13):817-8

7. Wang X, Kumar D, Seidman JD. Uterine lipoleiomyomas: a clinicopathologic study of 50 cases. Int J Gynecol Pathol. 2006 Jul; 25(3):239-42.

8. Zaibun Nisa et al. Uterine Lipoleiomyoma in a Premenopausal lady: Rare Presentation of an Uncommon Entity. Sch J Med Case Rep 2015; 3(2):76-8. 9. Jacobs JE, Markowitz SK. CT diagnosis of uterine lipoma. AJR Am J Roentgenol. 1988 Jun; 150(6):1335-6.

10. Johari B, Koshy M, Sidek S, Hanafiah M. Lipoleiomyoma: a rare benign tumour of the uterus. BMJ Case Rep. 2014 Oct 19; 2014. pii: bcr2014205814. doi: 10.1136/bcr-2014-205814.

11. Aizenstein R, Wilbur AC, Aizenstein S. CT and MRI of uterine lipoleiomyoma. Gynecol Oncol. 1991 Mar; 40(3):274-6.

12. Sonam Sharma, Charanjeet Ahluwalia, A.K. Mandal. A Rare Incidental Case of Lipoleiomyoma Cervix. Asian Pac. J. Health Sci., 2015 Jan; 2(1): 186-90.

13. Bajaj P, Kumar G, Agarwal K. Lipoleiomyoma of broad ligament: a case report. Indian J Pathol Microbiol. 2000 Oct; 43(4):457-8.

14. Kitajima K, Kaji Y, Imanaka K, Sugihara R. Sugimura K. MRI findings of uterine lipoleiomyoma correlated with pathologic findings. AJR Am J Roentgenol. 2007 Aug; 189(2):W100-4.

15. Jain A, Sinha NK, Khandelia B. Giant lipoleiomyoma of uterus mimicking ovarian dermoid cyst: a rare case report. Annals of Pathology and Laboratory Medicine. 2015 Feb 3; 2(1):C47-9.

16. Salman MC, Atak Z, Usubutun A, Yuce K. Lipoleiomyoma of broad ligament mimicking ovarian cancer in a postmenopausal patient: case report and literature review. J Gynecol Oncol. 2010 Mar; 21(1):62-4. doi: 10.3802/jgo.2010.21.1.62. Epub 2010 Mar 31.

17. Bernardini L, Zacutti A, Gorji N, Giannoni ML, Accorsi F, et al. A Case Report and Review of the Literature on Uterine Fatty Tumours (UFT): A Field of Heterogeneous Data. Int J Gynecol Clin Pract 2014; 1: 101. doi: http://dx.doi.org/10.15344/2394-4986/2014/101.

18. Mahendra Singh, Rachita Gulati, Adrija Pathak, Yogendra Verma, Neelima Sachaan. Lipoleiomyoma of Uterus: A Case Report. Journal of Evolution of Medical and Dental Sciences 2015 April; 4(28): 4893-6, DOI: 10.14260/jemds/2015/710

Case Report

19. Aung T, Goto M, Nomoto M, Kitajima S, Douchi T, Yoshinaga M, Yonezawa S. Uterine lipoleiomyoma: a histopathological review of 17 cases. Pathology international. 2004 Oct 1; 54(10):751-8. 20. Terada T. Huge lipoleiomyoma of the uterine cervix. Archives of gynecology and obstetrics. 2011 May 1; 283(5):1169-71.

.....

How to cite this article?

Gargade Chitrawati B, Deshpande Rangrao H. Uterine Lipoleiomyoma. Int J Med Res Rev 2016;4(1): 122-125. doi: 10.17511/ijmrr.2016.i01.019.

.....