

# International Journal of Medical Research and Review

E-ISSN:2320-8686 P-ISSN:2321-127X

Case Report

Malaria

2021 Volume 9 Number 6 November December

# A Rare Presentation of a Common Disease: A Diagnostic Dilemma

Maitra S.<sup>1\*</sup>, Yusuf S.<sup>2</sup>, Ray K.<sup>3</sup>, Singla R.<sup>4</sup>, Krishna De J.<sup>5</sup>, Basu S.<sup>6</sup>

DOI: https://doi.org/10.17511/ijmrr.2021.i06.08

- 1\* Somnath Maitra, Associate Professor, Department of General Medicine, JIMSH Budge, Kolkata, West Bengal, India.
- <sup>2</sup> Sk Adnan Yusuf, Senior Resident, Department of General Medicine, JIMSH Budge, Kolkata, West Bengal, India.
- <sup>3</sup> Koushik Ray, Assistant Professor, Department of Anatomy, JIMSH Budge, Kolkata, West Bengal, India.
- <sup>4</sup> Rahul Singla, Senior Resident, Department of Radiology, JIMSH Budge, Kolkata, West Bengal, India .
- <sup>5</sup> Jiban Krishna De, Professor, Department of Radiology, JIMSH Budge, Kolkata, West Bengal, India.
- <sup>6</sup> Subhadeep Basu, 2nd year DNB PGT, Department of General Medicine, JIMSH Budge, Kolkata, West Bengal, India.

Malaria affects millions of people across the globe. The classical clinical features may be absent, but the rapid diagnosis helps in early treatment and thus avoids complications. We present a case of coinfection of Plasmodium vivax and Plasmodium falciparum malaria in a female patient presenting with fever and pain abdomen and incidental detection of the splenic infarct. The co-infection is uncommon and treatment should target both to avoid complications. Also, the exact pathogenesis is un known and though splenic infarct is uncommon and missed due to lack of symptoms, it should be followed up.

Keywords: Co-infection, Plasmodium vivax, Plasmodium falciparum, Splenic infarct

#### Corresponding Author

Somnath Maitra, Associate Professor, Department of General Medicine, JIMSH Budge, Kolkata, West Bengal, India.

Email: som\_jeet@yahoo.co.in

#### How to Cite this Article

Somnath Maitra, Sk Adnan Yusuf, Koushik Ray, Rahul Singla, Jiban Krishna De, Subhadeep Basu, A Rare Presentation of a Common Disease: A Diagnostic Dilemma. Int J Med Res Rev. 2021;9(6):399-402. Available From

https://ijmrr.medresearch.in/index.php/ijmrr/article/view/1358

#### To Browse



Manuscript Received 2021-12-07

**Review Round 1** 2021-12-09

**Review Round 2** 2021-12-16

Review Round 3 2021-12-23 Accepted 2021-12-30

Conflict of Interest

Funding Nil

Ethical Approval

Plagiarism X-checker

Note



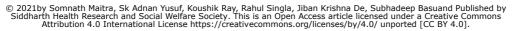



## Introduction

Malaria is one of the commonest parasitic infections causing a large number of deaths throughout the World. Humans are infected by 5 species, but infection with more than one species is uncommon in a single patient. The case discussed here is a female patient presenting with fever and pain abdomen due to malaria. Diagnosis revealed coinfection with vivax and falciparum malaria with incidental detection of splenic infarct which usually has a good prognosis.

## Case Report

A 32 years old female, a housewife by occupation, residing in South 24 Parganas district presents with fever for the last 3 days with chill and rigour with pain abdomen for the last one day in the right hypochondrium with a history of nausea and vomiting for the last 2 days without any history of loose motions. The pain increased in severity particularly with the rise of temperature without any radiation or relation to food. There was no history of myalgia, arthralgia, skin rash or any bladder bowel complaints. LMP was 7 days ago and there was no history of bleeding from any site. There was no significant past history treatment history or travel history. On examination, the patient was alert, conscious and cooperative without any signs of meningeal irritation. Mild pallor was present without any icterus or lymphadenopathy. Temperature was 1010F with tachycardia and normal blood pressure without any pedal edema.

Systemic examination revealed tender hepatomegaly and splenomegaly (non-tender) with right hypochondrial pain and tenderness without any ascites or dilated abdominal veins. Respiratory system examination revealed tachypnea with bi basal crepitations. Examination of other systems was unremarkable. A provisional diagnosis of enteric fever was done with differentials of malaria and scrub typhus as the patient resided in a Scrub typhus endemic area with a recent visit to a nearby jungle 7 days before the onset of fever.

The patient was treated with injection Ceftriaxone, injection Doxycycline, IV fluid, injection PPI, Ondansetron along with oral Paracetamol and drotaverine injection. The malaria slide showed ring forms, schizonts and gametocides of both Plasmodium Vivax and Plasmodium Falciparum

(Figure 1). MP Dual antigen was also positive for both vivax and falciparum. Hemoglobin was 10 gm/dl with normal TLC and platelet count. Peripheral blood smear revealed microcytic hypochromic anemia. Renal function tests were normal except mild hyponatremia and mild hypokalemia with normal amylase, lipase and LFT revealed no abnormality except mild hypoalbuminemia.NS1 antigen, Typhi Dot M, IgM Scrub Typhus antibody, IgM Leptospira antibody tests were negative with normal urine reports. The ferrokinetic study revealed mild iron deficiency anemia and Hemoglobin electrophoresis was unremarkable to rule out hemoglobinopathy. Chest x-ray, Echocardiography were normal with Whole Abdomen showing splenomegaly(12.15 cm) with enlarged liver(15.17 cm) without any evidence of acalculous cholecystitis and CECT Whole Abdomen revealed multiple wedges-shaped non-enhancing areas in the spleen suggestive of splenic infarcts(Figure 2). Upper GI Endoscopy revealed gastric erosions. Injection Artesunate 120 mg iv stat APST was given followed by similar doses after 12 hours and 24 hours of the first dose followed by 120 mg for the following five days. As there was no evidence of hypoglycemia, IV fluid 5% Dextrose which was started after diagnosis was stopped after 3 days. Fever started to subside after 24 hours of starting Artesunate and the patient started feeling better. Abdominal pain started to resolve and drotaverine was stopped after day 2 of starting anti-malarial.PPI was given orally. As G6 PD was normal primaquine tablet 15 mg od was started. The patient was discharged 9 days after admission and was referred to a Gastroenterologist for a splenic infarct.

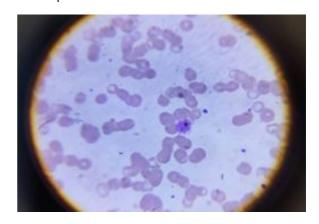

Figure 1: Ring forms, schizonts and gametocytes of Plasmodium vivax and Plasmodium falciparum.

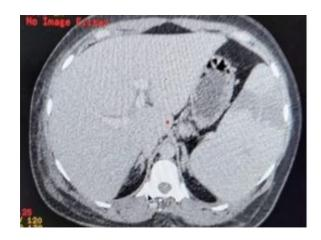

Figure 2: CECT Whole Abdomen showing splenic infarct.

#### Discussion

Malaria is a parasitic infection caused by protozoa Plasmodium which is transmitted by the female Anopheles mosquito. The 5 species causing human infections are P vivax, P falciparum, P ovale, P malariae and P knowlesi [1,2,3]. Among malaria patients, 5-7 % of cases are infected with more than one species and is also known in mosquito vectors [2]. After a blood meal by the mosquito, sporozoites enter liver cells within minutes and after a few weeks reach the bloodstream. The merozoites enter RBC and develop into trophozoites and schizonts over some days.RBC s ruptures result in fever and release of merozoites which enter new RBCs and repeat the process and thus increase the parasite burden. Plasmodium falciparum causes cytoadherence and rosette formation and causes microvascular damage. This is the probable mechanism of splenic infarct in the case. Annually 300-500 million cases of malaria occur worldwide [4]. mostly occurring in rural tropics below 1000 m elevations.1-3 million deaths occur per year, mostly children less than 5 years and most of the deaths are in rural areas of Sub Saharan Africa [4]. Thalassemia, sickle cell trait and G6 PD deficiency protects from death due to falciparum. Splenic complications are splenic infarction, spontaneous rupture of the spleen, hypersplenism, hyperreactive splenomegaly syndrome, ectopic spleen, cyst and torsion [5]. Splenic infarction is rare in malaria but may be missed due to underreporting and under-diagnosis [6,7]. Spleen rupture was more frequent with P. vivax according to some studies [8]. As patients are asymptomatic,

Splenic infarction is usually not detected. Splenic infarction has a benign course in malaria without any complications and does not have any operative indications [9]. Splenic infarctions occur due to ischemia of the parenchyma from arterial or venous occlusion [9]. Clinical studies suggest that in vivax-falciparum co-infection, P vivax may be protective with less severe disease and a lower level of parasites. Failure to detect co-infection at an early stage and treating for falciparum only, vivax may cause a persistent increase in parasite load and cause relapse.[10]

### Conclusion

The importance of the case lies in the fact that dual malaria infections are uncommon and further studies are needed to determine their incidence. The pathogenesis should also be determined that whether both the infections occur together or one preceeds the second infection.. Lastly, splenic infarction which is rare should be followed up although the prognosis is good.

## Reference

- 01. Cox-Singh, Janet, et al. Plasmodium knowlesi malaria in humans is widely distributed and potentially life threatening. " Clinical infectious diseases 46. 2 (2008): 165-171. [Crossref] [PubMed][Google Scholar]
- 02. Marchand RP, Culleton R, Maeno Y, Quang NT, Nakazawa S. Co-infections of Plasmodium knowlesi, P. falciparum, and P. vivax among Humans and Anopheles dirus Mosquitoes, Southern Vietnam. Emerg Infect Dis. 2011 Jul;17(7):1232-9. doi: 10.3201/eid1707.101551 [Crossref][PubMed] [Google Scholar]
- 03. William, Timothy, et al. Severe Plasmodium knowlesi malaria in a tertiary care hospital, Sabah, Malaysia. " Emerging infectious diseases 17. 7 (2011): 1248. [Crossref][PubMed][Google Scholar]
- 04. Centers for Disease Control and Prevention. Malaria. Available at http://www.cdc. gov/malaria. Accessed: Sep 15, 2011 [Crossref][PubMed][Google Scholar]
- 05. Zingman, Barry S., and Brant L. Viner. Splenic complications in malaria: case report and review. "
  Clinical Infectious Diseases 16.2 (1993): 223-232
  [Crossref][PubMed][Google Scholar]

- 06. Cinquetti G, Banal F, Rondel C, Plancade D, de Saint Roman C, Adriamanantena D, et al. Splenic infarction during Plasmodium ovale acute malaria: first case reported. " Malaria journal 9. 1 (2010): 1-3. [Crossref][PubMed][Google Scholar]
- 07. Kim A, Park YK, Lee JS, Chung MH, Kim ES. A case of symptomatic splenic infarction in vivax malaria. " The Korean journal of parasitology 45. 1 (2007): 55. [Crossref][PubMed][Google Scholar]
- 08. Imbert, Patrick, Christophe Rapp, and Pierre A. Buffet. Pathological rupture of the spleen in malaria: analysis of 55 cases (1958–2008). " Travel medicine and infectious disease 7. 3 (2009): 147-159 [Crossref][PubMed][Google Scholar]
- 09. Nores M, Phillips EH, Morgenstern L, Hiatt JR. The clinical spectrum of splenic infarction. " The American surgeon 64. 2 (1998): 182. [Crossref] [PubMed][Google Scholar]
- 10. Charoenpan P, Indraprasit S, Kiatboonsri S, Suvachittanont O, Tanomsup S. Pulmonary edema in severe falciparum malaria. Hemodynamic study and clinicophysiologic correlation. Chest. 1990 May;97(5):1190-7. doi: 10.1378/chest.97.5.1190 [Crossref][PubMed][Google Scholar]