E-ISSN:2320-8686 P-ISSN:2321-127X

**Research Article** 

Diagnosis

#### International Journal of Medical Research and Review

2019 Volume 7 Number 2 March-April



#### Role of Multiparametric MRI in Diagnosis of Prostate Cancer

Mathur M.<sup>1</sup>, Bains R.<sup>2\*</sup>, Kaur R.<sup>3</sup>, K. Badhan R.<sup>4</sup>, Sachin K.<sup>5</sup>, Mittal D.<sup>6</sup>

DOI: https://doi.org/10.17511/ijmrr.2019.i02.13

<sup>1</sup> Manoj Mathur, Professor, Department of Radiodiagnosis, Government Medical College, Patiala, Punjab, India.

<sup>2\*</sup> Rohan Bains, Junior Resident, Department of Radiodiagnosis, Government Medical College, Patiala, Punjab, India.

<sup>3</sup> Ramanpreet Kaur, Junior Resident, Department of Pathology, Government Medical College, Patiala, Punjab, India.

<sup>4</sup> Rajesh K. Badhan, Senior Resident, Department of Radiodiagnosis, Government Medical College, Patiala, Punjab, India.

<sup>5</sup> Sachin K, Junior Resident, Department of Radiodiagnosis, Government Medical College, Patiala, Punjab, India.

<sup>6</sup> Dimple Mittal, Junior Resident, Department of Radiodiagnosis, Government Medical College, Patiala, Punjab, India.

Aims: The main objectives of our study were to evaluate the role of Multiparametric MRI (mp-MRI) in diagnosis of carcinoma prostate and to compare the various MRI sequences used in MRI in evaluating carcinoma prostate with histopathological diagnosis kept as reference standard. Materials and Methods: This prospective cross-sectional study of 40 patients was performed by using various sequences used in mp-MRI i.e. T2 weighted imaging (T2WI), Diffusion Weighted Imaging (DWI), Magnetic Resonance Spectroscopy (MRS) and Dynamic Contrast Enhanced study (DCE). Findings of mp-MRI sequences were compared with histopathological diagnosis. Statistical analysiswasperformed using SPSS computer statistical program for window release 16. Results: Sensitivity, specificity, positive predictive value (PPV), negative predictive value (NPV) of DCE in diagnosing carcinoma prostate were 88.89%, 50.00%, 94.12% and 33.33% respectively where assensitivities, specificities, PPVs, NPVs of DWI and MRS were same in our study i.e. 94.44%, 75.00%, 97.14% and 60.00% respectively. Overall sensitivity, specificity, PPV, NPV of mp-MRI by combining these sequences were found to be 97.22%, 75%, 97.22% and 75% respectively. Diagnostic accuracies of DWI, DCE and MRS were 92.5%, 85% and 92.5% respectively and overall diagnostic accuracy after combining these sequences in mp-MRI was 95%. Conclusions: mp-MRI including all the sequences has very good role in evaluation of carcinoma prostate. Diagnostic accuracy of mp-MRI increases when all sequences used together to assess prostatic lesions, so all the sequences should be used together in prostate cancer evaluation rather than using individual sequences.

**Keywords:** T2 weighted imaging, T1 weighted imaging, Diffusion weighted imaging, Dynamic contrast enhanced imaging, MR spectroscopy

Correspondin	g Author	How to Cite this	Article To	Browse
Rohan Bains, Junior Res Radiodiagnosis, Government Pubjab, India. Email: rohanbains@gmail.cor	Medical College, Patiala, I I n	Mathur M, Bains R, Kaur R, B Mittal D. Role of Multiparametri Prostate Cancer. Int J Med Res 138. Available From https://ijmrr.medresearch.in/ind view/1046	c MRI in Diagnosis of Rev. 2019;7(2):130-	
Manuscript Received 2019-04-04	<b>Review Round 1</b> 2019-04-14	<b>Review Round 2</b> 2019-04-20	Review Round 3	<b>Accepted</b> 2019-04-2
Conflict of Interest No	<b>Funding</b> Nil	<b>Ethical Approval</b> Yes	Plagiarism X-checker 4%	Note
No © 2019 by Man Siddharth Health	Nil oj Mathur, Rohan Bains, Raman Research and Social Welfare So	Yes preet Kaur, Rajesh K. Badhan, Sach	4% in K, Dimple Mittal and Published by e licensed under a Creative Commons	6

#### Introduction

Prostate cancer is the second most common cancer in the world among males.At present, the diagnostic pathway for prostate cancer detection is initiated on prostate specific antigen (PSA) level with digital rectal examination (DRE) followed by systematic trans-rectal ultrasound guided (TRUS) biopsy which has resulted in increased detection of prostate cancer with migration of stage toward low risk disease [1]. Multiparametric magnetic resonance imaging (mp-MRI), which is the combination of the morphological assessment of T2-weighted imaging (T2WI) with diffusion-weighted imaging (DWI), dynamic contrast-enhanced (DCE) perfusion imaging and spectroscopic imaging (MRSI), has been extensively studied in recent years[2-3].

On T2 weighted (T2W) images, the central and transitional zones cannot be distinguished and are collectively called the central gland. Central gland is separated from the peripheral zone by a thin pseudocapsule [4]. On T2W images, the peripheral zone shows high signal intensity, which is either equal to or more than that of the fat in the vicinity and the central gland displays a low or heterogeneous T2 signal intensity. Low signal intensity in the peripheral zone on T2WI is suspicious [5].

DWI uses the property of constant Brownian motion of the water molecules in tissue which is affected by increased cellularity, tissue organization, extracellular space, and integrity of cell membranes. Prostate cancer foci are visualized on DWI images as areas of restricted diffusion (high signal intensity), with corresponding low signal intensity on Apparent Diffusion Coefficient (ADC) maps [6]. During dynamic contrast enhanced (DCE) MRI, a bolus of intravenous contrast medium (gadolinium) is injected and serial, rapid sequences are obtained. The objective of DCE-MRI is to demonstrate the increased enhancement of the prostate cancer compared with normal prostatic tissue, which correlates with tumor angiogenesis. Prostate cancer typically enhances faster and to a greater extent than the surrounding prostate and will also show more rapid washout of contrast [7].

Magnetic resonance spectroscopic imaging provides information about specific metabolites with in prostatic tissue and the analysis is performed by measuring the resonance peaks of various biochemical metabolite levels such as citrate, creatine and choline. In prostate cancer, citrate is expected to decline while choline is expected to rise. This ratio of choline and creatine to citrate is therefore indicator of malignancy [8].

Although individual imaging sequences have utility in the detection of prostate cancer, results are optimized by multiparametric (mp) MRI, which combines all of the sequences in an integrated fashion to improve specificity [9].

### **Materials and Methods**

**Setting and type of study:** This cross-sectional study was carried out on 40 patients in Department of Radiodiagnosis, Government Medical College, Rajindra Hospital, Patiala who were referred to department of radiodiagnosis as suspected case of prostate cancer from clinical departments of Government Medical College, Rajindra hospital, Patiala.

#### **Inclusion Criteria**

- Patient in whom suspicion of prostate cancer was present.
- Patient giving consent for MR imaging and were willing to enroll in study.

#### **Exclusion Criteria**

- Patient having cardiac pacemaker, electromagnetic implant.
- Patient not giving consent.

#### Equipment

MR techniques by 1.5-T superconductive scanner (Siemens 1.5T Magnetom Aera MRI machine)

Histopathological examination of prostatic biopsy using haemtoxylin and eosin stain

**MR sequences used:** Morphological imaging with standard T1 and T2 weighted imaging and advanced techniques including functional and physiological MR imaging (DWI, MRS, DCE etc) which allow extension of obtainable information beyond anatomic assessment.

Parameters	Axial	T2W (Three	Axial	Axial 3D	Axial T1
	T1W	planes)	DWI	DCE	post-Gd
Pulse	SPGR	FSE	EPI	SPGR	SPGR
sequence					
TR (ms)	385	3,500	2,500	3.6	385
TE (ms)	6.2	102	65.7	1.3	6.2
FOV (cm)	16	16	18x10.8	26	16
ST (mm)	3	3	3	5	3

Spacing (mm)	0	0	0	0	0
Matrix	384 x 192	384 x 224	128 x 96	256 x 160 x	384 x 192
				0	
In-plane dimension	≤0.7 x	≤0.7 x	≤2.5 x	≤2 x ≤2	≤0.7 x
b (phase [mm] x	≤0.4	≤0.4	≤2.5		≤0.4
frequency [mm])					
Remarks			b-values:	Preferred	
			0.500,	temporal	
			and 1,400	resolution is	
			s/mm2c	<7 seconds,	
				total	
				observation	
				rate is >2	
				minutes	

**Technique-** Patient were examined in supine position with proper positioning. Pelvic phased array coil was used as receiver coil for mp-MRI study of prostate. A plane localizer using three orthogonal planes were used to obtain rapid, distortion free images. Following protocols were used:-

Classical spin-echo sequences in axial, coronal and sagittal planes were used to obtain T1W images, fast spin-echo sequences were used to obtain T2W images. Rapid single shot spin-echo EPI (Echoplaner Imaging Sequence) was used to obtain DWI followed by MRS sequence. Then axial 3D DCE imaging of prostate was done by using bolus of gadolinium as contrast agent and sequential images were acquired.

#### Results

In present study, 40 patients were included; Mean age of patients was 68.23 years. Youngest patient in study was 50 years old and oldest was 82 years old. The mean prostate volume was 60.68 ml. All the patients included in present study had increased PSA levels with mean PSA level of 38 ng/ml. In mp-MRI examination, peripheral zone was involved in all patients included in the study. However both peripheral zone and central gland were involved in 22 (55%) patients.

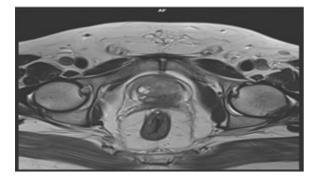

Figure-1: Axial T2WI showing hypointense lesion arising from the peripheral zone

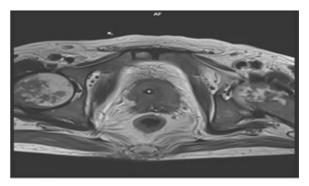

Figure-2:Axial T2WI: Hypointense area in both peripheral zone and central gland with heterogeneous signal intensity in femur head bilaterally indicative of bone metastasis

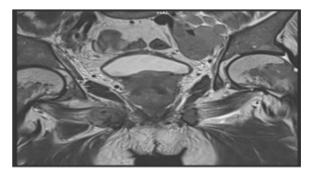

Figure-3: Coronal T2WI: extension of prostatic lesion into UB and enlarged lymph nodes

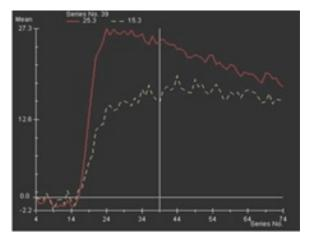

Figure-4: Dynamic contrast enhancement curve indicating early enhancement and washout of contrast in involved part of prostate

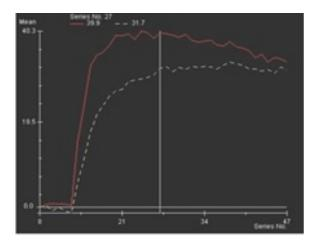

Figure-5:> Dynamic contrast enhancement curve: early uptake and wash out of contrast by tumor tissue is seen

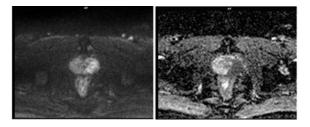

Figure-6: DWI and ADC images showing diffusion restriction in involved left part of prostate.

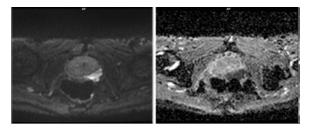

Figure-7: Lesion in left peripheral zone is showing restricted diffusion on DWI

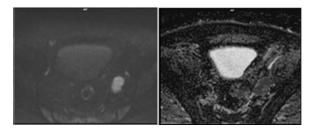

Figure-8: Metastatic lymph node on left showing restriction diffusion on DWI and ADC images.

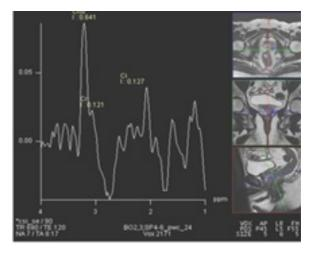

Figure-9: MRS: Increase in choline + creatine/citrate ratio in involved part of prostate indicating malignancy.

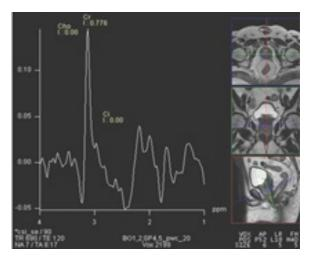

Figure-10:> MRS of involved prostate indicating increase in creatine+choline/citrate ratio indicating malignancy'

27 (67.5%) of total patients had breach in capsule and had extracapsular extension. Capsule was intact in 13 (32.5%) patients. Out of total 40 patients included in study, 27 (67.50%) patients had lesions with extraprostatic extension with involvement of Neurovascular bundles (NVB), SV (Seminal Vesicles), Urinary Bladder (UB), rectum and Obturator muscles (OM). 13 (32.5%) patients had lesions confined to the prostate with no evidence of extraprostatic extension.6 (15%) patients out of total 40 patients had bony metastatic lesions in mp-MRI examination and lymph nodes were involved in 12 (30%) patients. Both lymph nodal involvement and bony metastasis were observed in 6 (15%) patients.

## Table-I: DCE (Dynamic Contrast Enhancement)wise Distribution of Patients.

DCE	No. of Patients	Percentage
Yes	34	85%
No	06	15%
Total	40	100%

On DCE imaging, early enhancement and washout of contrast was seen in the involved regions of prostate in 34 (85%) out of total 40 (100%) patients. Prostatic lesions in 6 (15%) patients didn't show significant enhancement on DCE images as compared to normal prostate tissue.

## Table-II: DWI (Diffusion Weighted Imaging)wise Distribution of Patients

DWI	No. of Patients	Percentage
Yes	35	87.50%
No	05	12.50%
Total	40	100%

Diffusion restriction was seen in involved regions of prostate on DWI in 35 (87%) patients out of 40(100%). In prostatic lesions of remaining 5 (12.5%) patients, no diffusion restriction was visualised on DWI.

## Table-III:MRS (MR spectroscopy) wiseDistribution of Patients.

MRS (ch+cr/ci ratio)	No. of Patients	Percentage
Increased	35	87.50%
WNL	05	12.50%
Total	40	100%

Increased ch+cr/ci ratios were observed in involved regions of prostate in 35 (87.50%) patients on MRS study as compared to normal prostate tissue. Lesions in prostate of 5 (12.5%) patients did not show increase in choline peak and decrease in citrate peak on MRS examination so ch+cr/ci ratios were with in normal limits in prostatic lesions.

#### Table-IV: Histopathological Diagnosis

Histopathological Diagnosis	No. of Patients	Percentage
Adenocarcinoma	36	90%
Benign	04	10%
Total	40	100%

In 36 (90%) patients out of total 40 (100%), lesions in prostate were histopathologically diagnosed as adenocarcinoma. Lesions in rest of the patients i.e. 4 (10%) were histopathologically proved as benign lesions.

Table-V:Sensitivity,Specificity,PositivePredictive, and Negative Predictive Values of

#### DCE(Dynamic Contrast Enhancement) for Prostate Cancer

DCE	Histopathological Diagnosis		Total
	Adenocarcinoma	Benign	
Present	32	02	34
Absent	04	02	06
Total	36	04	40

Out of total 34 patients, who displayed early enhancement and washout on DCE-MRI study of prostatic lesions, 32 were histopathologically diagnosed as adenocarcinoma and 2 were diagnosed as benign lesions. Statistical analysis was performed and sensitivity, specificity, PPV, NPV and diagnostic accuracy were calculated as 88.89%, 50.00%, 94.12%, 33.33% and 85% respectively.

# Table-VI:Sensitivity,Specificity,PositivePredictive,andNegativePredictiveValues ofDWI(Diffusion weighted images)forProstateCancer

DWI	Histopathological Diagnosis		Total
	Adenocarinoma	Benign	
Present	34	01	35
Absent	02	03	05
Total	36	04	40

Prostatic lesions of 34 (out of 35) patients, in which diffusion restriction was seen, were histopathologically diagnosed as adenocarcinoma. Histopathologically proved cancerous prostatic lesions of 2 patients did not show restricted diffusion on DWI. Sensitivity and Specificity of DWI were 94.44% and 75.00% respectively. Positive Predictive Value, Negative Predictive Value and Diagnostic accuracy were found to be 97.14%, 60.00% and 92.5% respectively.

## Table-VII:Sensitivity,Specificity,PositivePredictive and Negative Predictive Values ofMRS (MR Spectroscopy) for Prostate Cancer

MR Spectroscopy	Histopathological Diagnosis		Total
	Adenocarinoma	Benign	
I	34	01	35
WNL	02	03	05
Total	36	04	40

On MRS, 34 histopathologically diagnosed prostate cancer patients had increased cr+ch/ci ratios in prostatic lesions and only one patient with benign lesion displayed increase in ch+cr/ci ratio. Sensitivity and Specificity of DWI were 94.44% and 75.00% respectively. Positive Predictive Value, Negative Predictive Value and Diagnostic accuracy were calculated as 97.14%, 60.00% and 92.5%

Respectively.

Table-VIII:Sensitivity,Specificity,PositivePredictive and Negative Predictive Values ofMP-MRI for Prostate Cancer.

Multiparametric MRI	Histopathological Diagnosis		Total
	Adenocarinoma	Benign	
Present	35	01	36
Absent	01	03	04
Total	36	04	40

Combined sensitivity, specificity, PPV, NPV and diagnostic accuracy for all sequences used were calculated as 97.22%, 75%, 97.22%, 75% and 95% respectively.

#### Discussion

Diagnosing and evaluating patients with carcinoma prostate in their early stage is most important in patient care and management.

Role of DCE Study in Evaluation of Prostate Cancer- DCE study is based on the tumor angiogenesis. Tumor vessels are leaky and fast exchange of blood and contrast is seen between tumor vessels and capillaries. It is interpreted on imaging as early rapid contrast enhancement followed by relatively rapid decline in cancerous tissue as compared to normal tissue. However some regions of prostate contain both malignant and benign cells so interpretation is difficult in these regions. To overcome this limitation, dynamic curve analysis of prostatic lesions is performed. Dynamic curves analysis has three components in malignant tissue i.e. rapid increase, plateau and decline. All these three components of curve are compared with the curve made on normal tissue. Tissue with more malignant component shows rapid increase and relative early decline as compared to the normal tissue[10]. Sensitivity of DCE-MRI for prostate cancer evaluation and diagnosis in present study was 88.89% which is close to sensitivity in study by 90%. Kurhanewicz et al [11] (2008) i.e. Sensitivities of DCE-MRI in various studies compared were in range of 43% to 90%. Specificity in present study is close to specificity in study by Aydin et al [12] (2012). In present study, PPV of DCE was 94.12% which is close to result in study by Kurhanewicz et al [11] (2008).

**Role of DWI in Evaluation of Prostate Cancer:** DWI is based on the microscopic mobility of water and its restriction by other components i.e. tissue cellularity, tissue organisation, extracellular space and cell membrane integrity. These factors are measured by calculating apparent diffusion coefficient (ADC) from DWI. Diffusion restriction is more in tissues with high cellularity such as malignant tissues. Low ADC values are seen in tissues having malignant cells. Involved lymph nodes also show diffusion restriction on DWI. This can be interpreted on images as high signal on diffusion image and corresponding low signal on ADC maps [13]. Sensitivity of DWI in present study was 94.4% which is close to sensitivities in studies by Reinsberg et al [14], Yamamura et al [15] (2010) and Jagannathan et al [16] (2017) i.e. 93.3%, 92% and 89.5% respectively. In present study, the specificity of DWI for prostate cancer diagnosis was 75% which is more than specificity of DWI in studies by Reinsberg et al[14] (2007) and AbdelMaboud et al [17] (2013) i.e. 57.4% and 62% respectively, and less than specificities of DWI in other studies mentioned above. Negative predictive value (NPV) of DWI in present study was 60%. Positive predictive value (PPV) of DWI for prostate cancer detection was 94.4% in study by Jagannathan et al [16] (2017) which is close to PPV of DWI in present study i.e. 97.14%.

Role of MRS in Evaluation of Prostate Cancer: MRS measures the level of specific metabolites in prostate gland i.e. choline (ch), creatine (cr) and citrate (ci). Choline and citrate peaks are very close to each other and some timesits difficult to differentiate between two peaks. Concentration of ci is high in normal prostate tissue and low in malignant tissue. MRS was performed on suspicious lesions in both central gland and peripheral zone of prostate and concentrations of these metabolites were calculated [18]. We used ratio of ch+cr/ci for malignant tissue detection and ratio of more than 1 was considered significant for diagnosis of prostate cancer. Prostatitis can interfere with MRS measurements so we excluded the patients having previous history of prostatitis. Sensitivities of MRS for prostate cancer diagnosis in studies by Reinsberg et al [14] (2007) and Yamamura et al [15] (2010) were 93.3% and 92% respectively which are very close to the sensitivity of MRS in present study ie 94.4%. Specificity of MRS in study by Reinsberg et al [14] (2007) was 73.2% and specificity of MRS in present study was 75%. PPV and NPV of MRS to diagnose prostate cancer in study by Jagannathan et al [16] (2017) were 76.2% and 40% respectively. PPV and NPV of MRS in present study were calculated as 97.1% and 60% respectively.

Role of Multiparametric MRI (Combining all Sequences) in Evaluation of Prostate Cancer: All sequences were used at the same time for the diagnosis of mp-MRI in our study to neutralize the pitfalls of individual sequences. Sensitivity of mp-MRI in present study was 94% which is close to the results in above mentioned studies. Sensitivity of mp-MRI was lowest in study by Anderson et al [19] 2014 i.e. 67% and highest in study by Thestrup et al [20] (2016) i.e. 100%. Specificities of mp-MRI in various studies were in range of 23% to 74%. Specificities in studies by Tanimoto et al [21](2007) and Anderson et al [19] (2014) were 74% and 73% which are close to the results in present study i.e. 75%. In studies by Abd-Alazeez et al [22] (2014), Anderson et al [19] (2014) and Jagannathan et al [16] (2017), positive predictive values (PPVs) were found to be 89%, 85% and 81.8%. Positive predictive value of mp-MRI in present study was 97.22%. Negative predictive values (NPVs) in studies by Abd-Alazeez et al [22] (2014), Hauth et al [23] (2015), Jagannathan et al [16] (2017) and Ahmed HU [61] (2017) were 72%, 81.9%, 75% and 76% respectively which are close to negative predictive value in present study i.e. 75%.

#### Conclusion

Mp-MRI including all the sequences i.e. T2WI, DWI, MRS and DCE, has very good role in evaluation of carcinoma prostate. Sensitivity, specificity and diagnostic accuracy of DWI and MRS are more than that of DCE-MRI. Mp-MRI is very good tool in differentiating benign from malignant prostatic lesions. Sensitivity specificity and diagnostic accuracy increases when all sequences (T2WI, DWI, MRS and DCE) are used in combination so all the sequences should be used together in prostate cancer evaluation rather than using individual sequences. Various authors contributed in different ways like patient motivation, monitoring patients during MRI examination, collecting biopsy reports from pathology department and guiding the technicians in their work, example guiding them to follow proper protocol for various sequences used.

# What this study adds to existing knowledge

Mp-MRI should be included in routine workup of patient suspected of carcinoma prostate and it should be conducted before biopsy to detect the site, size and extension of lesion.

## Source(S) of support

1.5-T superconductive scanner (Siemens 1.5T MagnetomAera MRI machine)adolinium contrast agent from Jan Aushadhi Store Rajindra hospital Patiala

#### Reference

01. Siegel R, Ma J, Zou Z, Jemal A. Cancer statistics, 2014. CA Cancer J Clin. 2014;64(1)9-29.

[Crossref]

- 02. Schimmöller L, Quentin M, Arsov C, Hiester A, Buchbender C, Rabenalt R et al. MR-sequences for prostate cancer diagnostics- validation based on the PI-RADS scoring system and targeted MR-guided in-bore biopsy. European radiology. 2014;24(10)2582-9. [Crossref]
- 03. Petrillo A, Fusco R, SetolaSV,Ronza FM, Granata V, Petrillo M et al. Multiparametric MRI for prostate cancer detection- Performance in patients with prostate-specific antigen values between 2,5 and 10 ng/mL. Journal of Magnetic Resonance Imaging. 2014;39(5)1206-12. [Crossref]
- 04. Ravizzini G, Turkbey B, Kurdziel K, Choyke PL. New horizons in prostate cancer imaging. Eu ropean journal of radiology. 2009;70(2)212-26. [Crossref]
- 05. Puech P, Huglo D, Petyt G, Lemaitre L, Villers A. Imaging of organ-confined prostate cancerfunctional ultrasound, MRI and PET/computed tomography. Current opinion in urology. 2009;19(2)168-76. [Crossref]
- 06. Gibbs P, Pickles MD, Turnbull LW. Diffusion imaging of the prostate at 3,0 tesla. Investigative radiology. 2006;41(2)185-8. [Crossref]
- 07. Fuchsjäger M, ShuklaDave A, Akin O, Barentsz J, Hricak H. Prostate cancer imaging. Act a Radiol. 2008;49;10720. [Crossref]
- 08. ZakianKL,Sircar K, Hricak H, Hui-Ni C, Dave AS, Ebehardt S et al. Correlation of proton MR sp ectroscopic imaging with gleason score based on step-section pathologic analysis after radical pr ostatetectomy. Radiology. 2005;234(3)804-14. [Crossref]

- 09. Delongchamps NB, Rouanne M, Flam T, Benvon F, Literatore M, erbib M et al. Multiparametric magnetic resonance imaging for the detection and localization of prostate cancer- combination of T2- weighted, dynamic contrast-enhanced and diffusion-weighted imaging. BJU Int. 2011;107;1411-18. [Crossref]
- A Verma S, Turkbey B, Muradyan N, Rajesh. Overview of Dynamic MRI in prostate cancer diagnosis and management. AJR. 2012 Jun;198(6)1277-88. [Crossref]
- 11. Kurhanewicz J, Vigneron D, Carroll P, Coakley F. Multiparametric magnetic resonance imaging in prostate cancer- present and future. Current opinion in urology. 2008;18(1)71-7. [Crossref]
- 12. Aydin H, Kizilgöz V, Tatar IG, Damar C, Ugan AR, Paker I, Hekimoğlu B. Detection of prostate cancer with magnetic resonance imagingoptimization of T1-weighted, T2-weighted, dynamic-enhanced T1-weighted, diffusionweighted imaging apparent diffusion coefficient mapping sequences and MR spectroscopy, correlated with biopsy and histopa-thological findings. J Comput Assist Tomogr. 2012;36(1)30-45. [Crossref]
- 13. Tamada T, Prabhu V, Li J, Babb JS, Taneja SS, Rosenkrantz AB. Prostate cancer- diffusionweighted MR imaging for detection and assessment of aggressiveness comparison between conventional and kurtosis models. Radiology. 2017 Apr 10;284(1)100-8. [Crossref]
- 14. Reinsberg SA, Payne GS, Riches SF, Ashley S, Brewster JM, Morgan VA et al. Combined use of diffusion-weighted MRI and 1H MR spectroscopy to increase accuracy in prostate cancer detection. AJR Am J Roentgenol. 2007;188(1)91-8. [Crossref]
- 15. Yamamura J, Salomon G, Buchert R, et al. MR Imaging of Prostate Cancer- Diffusion Weighted Imaging and (3D) Hydrogen 1 (1H) MR Spectroscopy in Comparison with Histology. Radiology Research and Practice. 2011;616852;1-9. [Crossref]

- 16. Jagannathan D, Indiran V. Accuracy of Diffusion Weighted Images and MR Spectroscopy in Prostate Lesions-Our Experience with Endorectal Coil on 1,5 T MRI. Journal of clinical and diagnostic research- JCDR. 2017;11(5)TC10. [Crossref]
- AbdelMaboud NM, Elsaid HH, Aboubeih EA. The role of diffusion–Weighted MRI in evaluation of prostate cancer. The Egypt J Radiol Nucl Medi. 2014;45(1)231-6. [Crossref]
- Kurhanewicz J, Vigneron DB. Advances in MR spectroscopy of the prostate. Magnetic resonance imaging clinics of North America. 2008 Nov 1;16(4)697-710. [Crossref]
- Anderson ES, Margolis DJ, Mesko S, Banerjee R, Wang PC, Demanes DJ et al. Multiparametric MRI identifies and stratifies prostate cancer lesions- implications for targeting intraprostatic targets. Brachy therapy. 2014;13(3)292-8. [Crossref]
- 20. Thestrup KC, Logager V, Baslev I, Møller JM, Hansen RH, Thomsen HS. Biparametric versus multiparametric MRI in the diagnosis of prostate cancer. Acta radiologica open. 2016;5(8)1-8. [Crossref]
- 21. Tanimoto A, Nakashima J, Kohno H, Shinmoto H, Kuribayashi S. Prostate cancer screening- the clinical value of diffusion-weighted imaging and dynamic MR imaging in combination with T2-weighted imaging. J Magn Reson Imaging. 2007;25(1)146-52. [Crossref]
- 22. Abd-Alazeez M, Kirkham A, Ahmed HU, Arya M, Anastasiadis E, Charman SC et al. Performance of multiparametric MRI in men at risk of prostate cancer before the first biopsy- a paired validating cohort study using template prostate mapping biopsies as the reference standard. Prostate cancer and prostatic diseases. 2014;17(1)40-6. [Crossref]
- 23. Hauth E, Hohmuth H, Cozub-Poetica C, Bernand S, Beer M, Jaeger H. Multiparametric MRI of the prostate with three functional techniques in patients with PSA elevation before initial TRUSguided biopsy. The British journal of radiology. 2015;88(1054)20150422. [Crossref]

24. Ahmed HU, Bosaily AE, Brown LC, Gabe R, Kaplan R, Parmar MK et al. Diagnostic accuracy of multi-parametric MRI and TRUS biopsy in prostate cancer (PROMIS)- a paired validating confirmatory study. The Lancet. 2017;389(10071)815-22. [Crossref]